## IVERMECTIN and MEBENDAZOLE Testimonial - my 36 year old European patient clears aggressive 3.5cm breast lesion in 3 months!



DR. WILLIAM MAKIS MD NOV 23, 2024 · PAID







Share





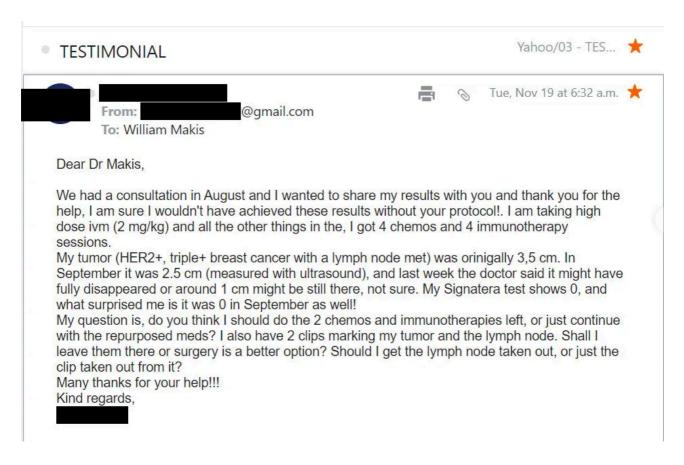

On Wednesday, August 14, 2024, 10:39:41 a.m. MDT,

Hi William,
My name is [I'm from [Curope]] (Europe) and I have stage 2 invasive breast cancer which has spread to one lymph node. I would like to book a consultation with you the soonest possible, I speak English at an almost native level.

Many thanks and regards,

- One of my International patients
- 36F with Stage 2 Breast Cancer, 3.5cm, Grade 3 with lymphovascular invasion
- 3 month PROTOCOL:
- Ivermectin 2mg/kg/day
- Mebendazole 1500mg/day
- combined with chemo and immunotherapy
- Tumor now either disappeared or less than 1cm

## My Take....

Oncologists could be getting better results, like this. But they don't want to.

They're not interested in repurposed drugs.

This was one of my more aggressive protocols but 3 months later, and there's virtually nothing left of the cancer.

We still need confirmation with PET/CT but what a response!



## Discussion about this post

Con	nments Restacks	
	Write a comment	•
	M.T. Nov 23 What does 1mg/kg a day mean!  ○ LIKE (3) ○ REPLY ↑ SHARE	•••
	27 replies	
	John Alton Nov 23  Dr. John Campbell has a good video reviewing a study on Fenbendazole. It has had ov 150k views and over 2,700 comments in one day. <a href="https://www.youtube.com/watch?v=5Q5QjEPGNNg">https://www.youtube.com/watch?v=5Q5QjEPGNNg</a> C LIKE (2) ○ REPLY ↑ SHARE	er

48 more comments...